

A rare case of Placenta previa with associated hemorrhage (Placental Thrombosis) - J. J. ...



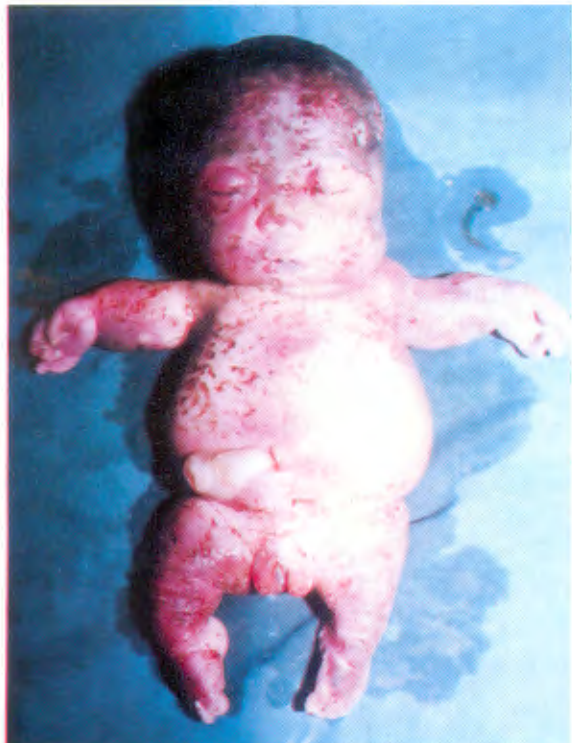

Fig. 1. Placental thrombosis in a newborn with extensive hemorrhagic lesions on the face, chest, and limbs.

The clinical picture is characterized by the presence of extensive hemorrhagic lesions on the face, chest, and limbs, which are characteristic of placental thrombosis. The lesions are typically red and hemorrhagic, and they are often accompanied by a high degree of tissue necrosis. The condition is rare and is usually associated with a high mortality rate. The pathogenesis of the condition is still unclear, but it is thought to be related to a defect in the placental circulation. The condition is usually diagnosed by a physical examination and a histological examination of the placenta. The treatment is supportive and includes the use of antibiotics and blood transfusions. The prognosis is poor, and the mortality rate is high.